

Cardiac POCUS for the Hematologist

Milla Kviatkovsky, DO, MPH
UCSD Division of Hospital Medicine



Cardiac Ultrasound Keys

- Purpose: To answer clinical question at the bedside
- Examples: Yes or no questions
 - Does my patient have a pericardial effusion?
 - What is the gross ejection fraction of my patient?
 - Is there evidence of Right heart strain?
 - Will my patient respond to fluids? Is my patient volume overloaded?
- Not meant to replace formal Echocardiography



Probe Selection

- Phased Array Probe
- Low Frequency, High Penetration
- Small Footprint to Fit in between rib spaces



Holding the Probe

- Like a pencil
- Brace your hand on the patient to prevent sliding
- Use ample amount of gel

Patient Positioning

- Supine or Left Lateral Decubitus (usually improves image quality)



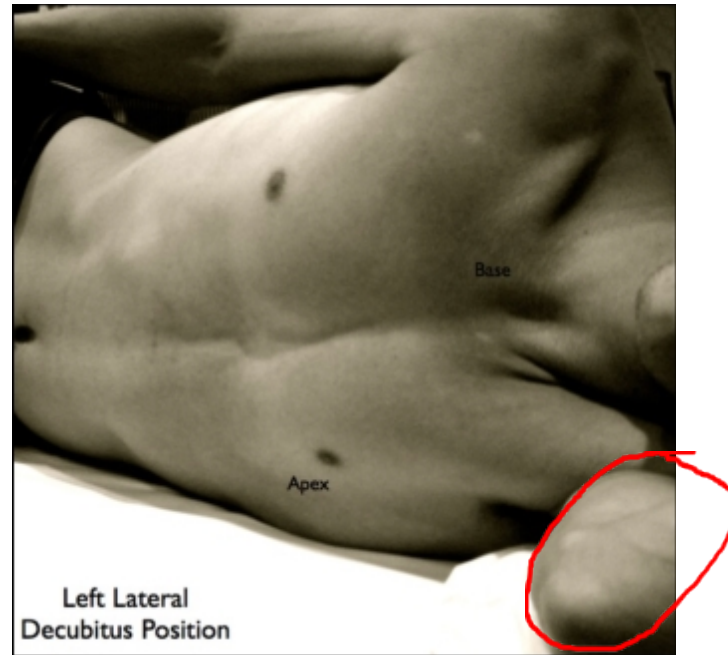

Parasternal Long Position



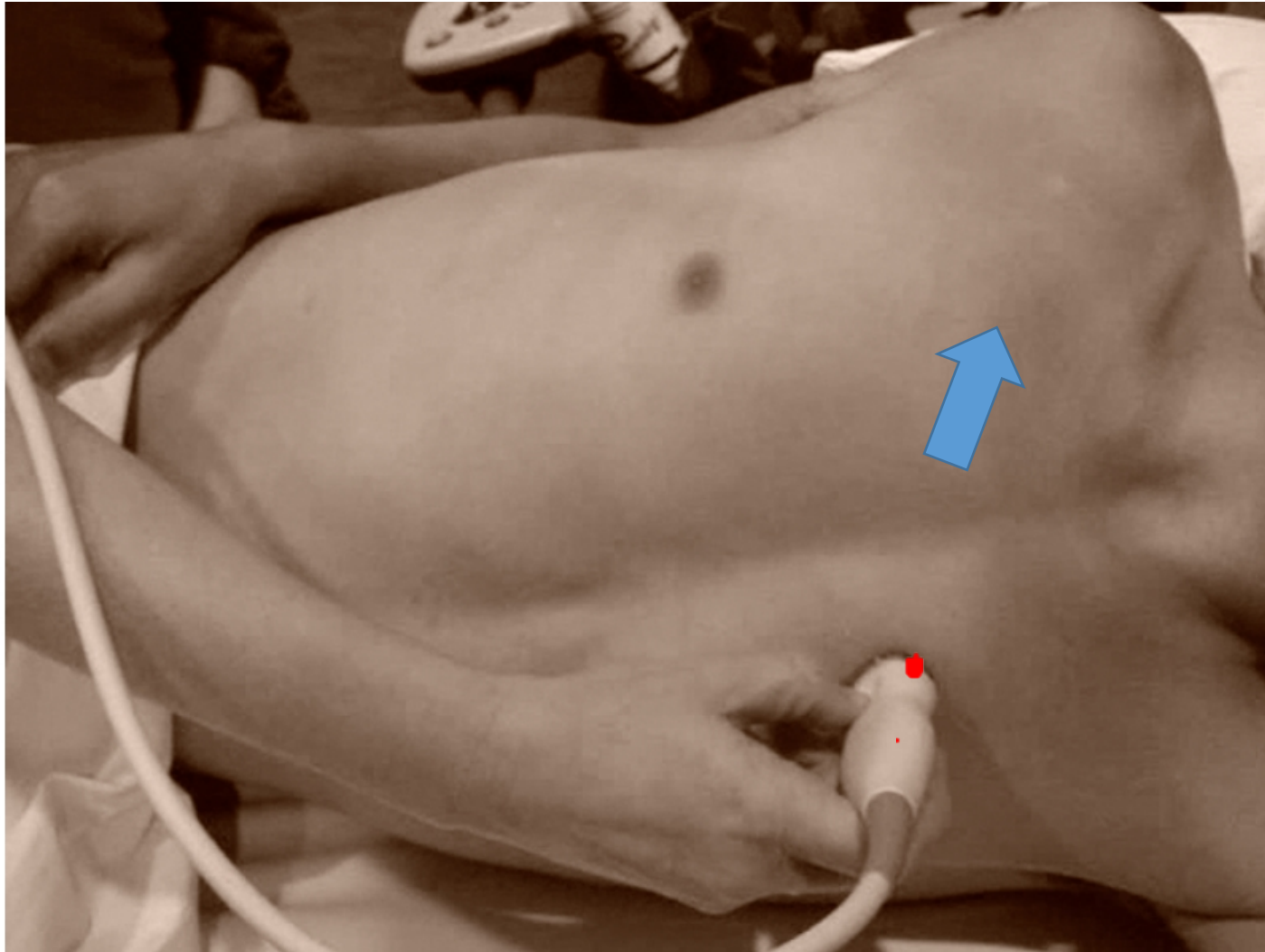

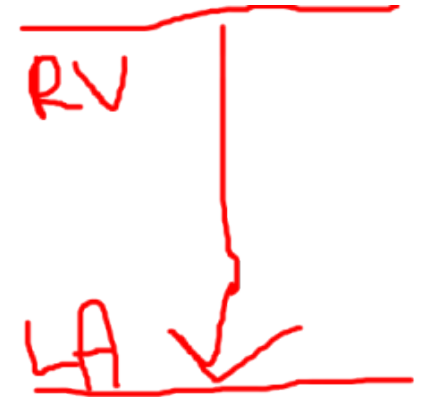

Parasternal Long Axis View

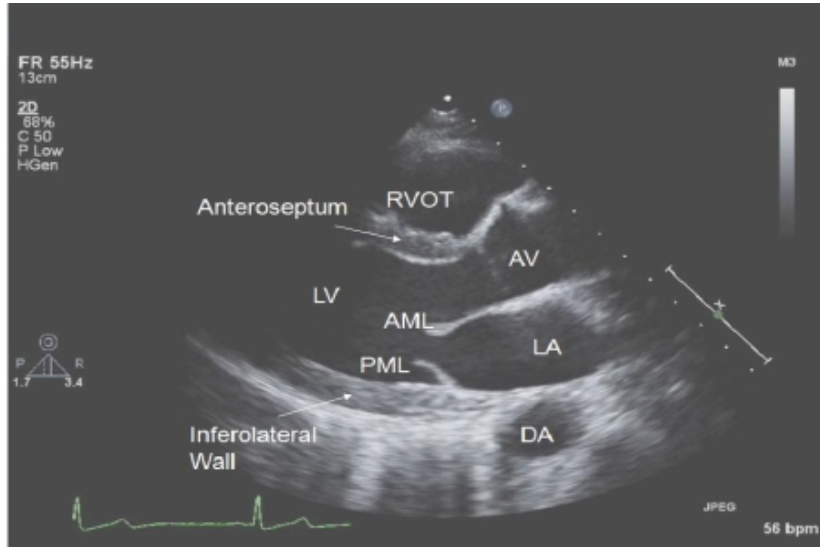

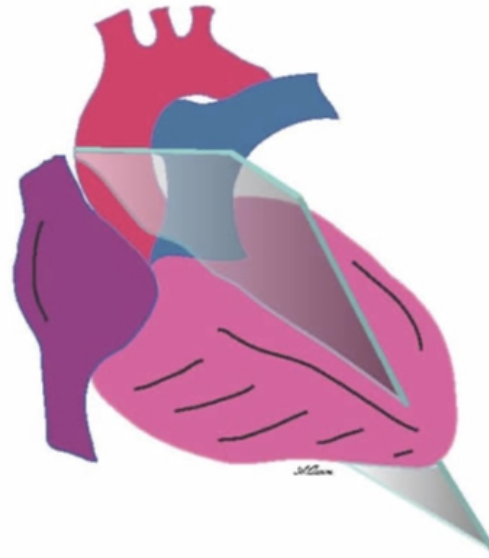

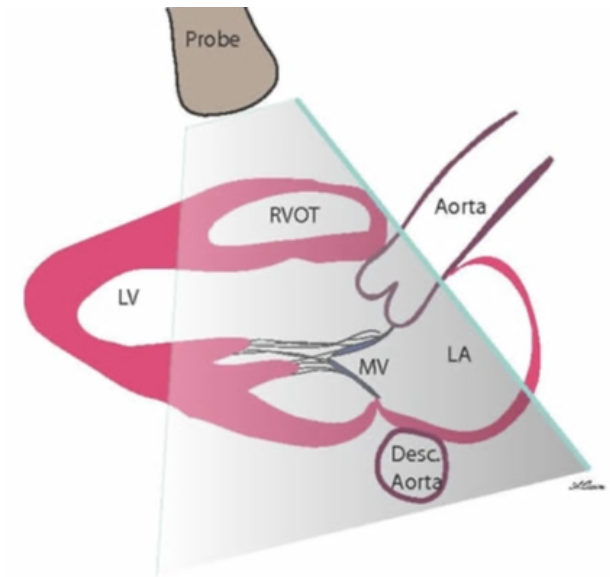

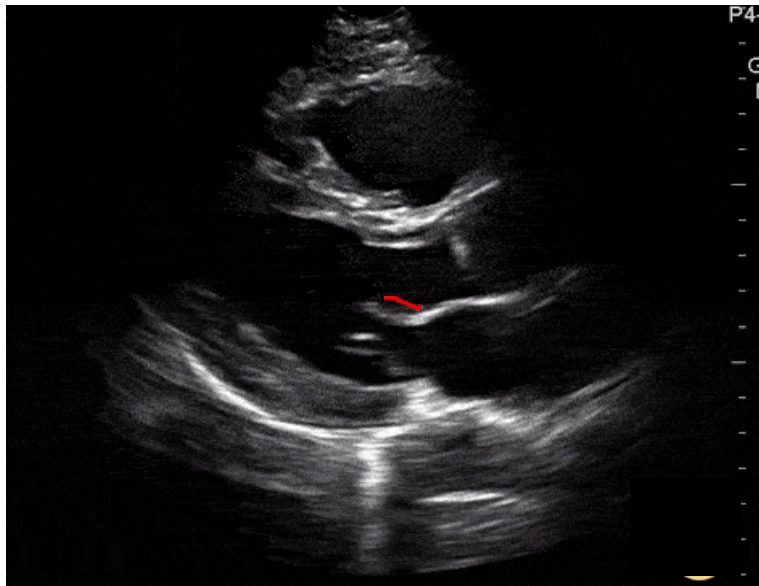

Parasternal Long: Interpretation

- Evaluate for Effusion
- LV Function
 - LV wall thickening
 - Change in chamber size
 - EPSS (end point septal separation)
- Functional Assessment
 - Hyperdynamic vs normal vs decreased



Parasternal Short: Patient Positioning



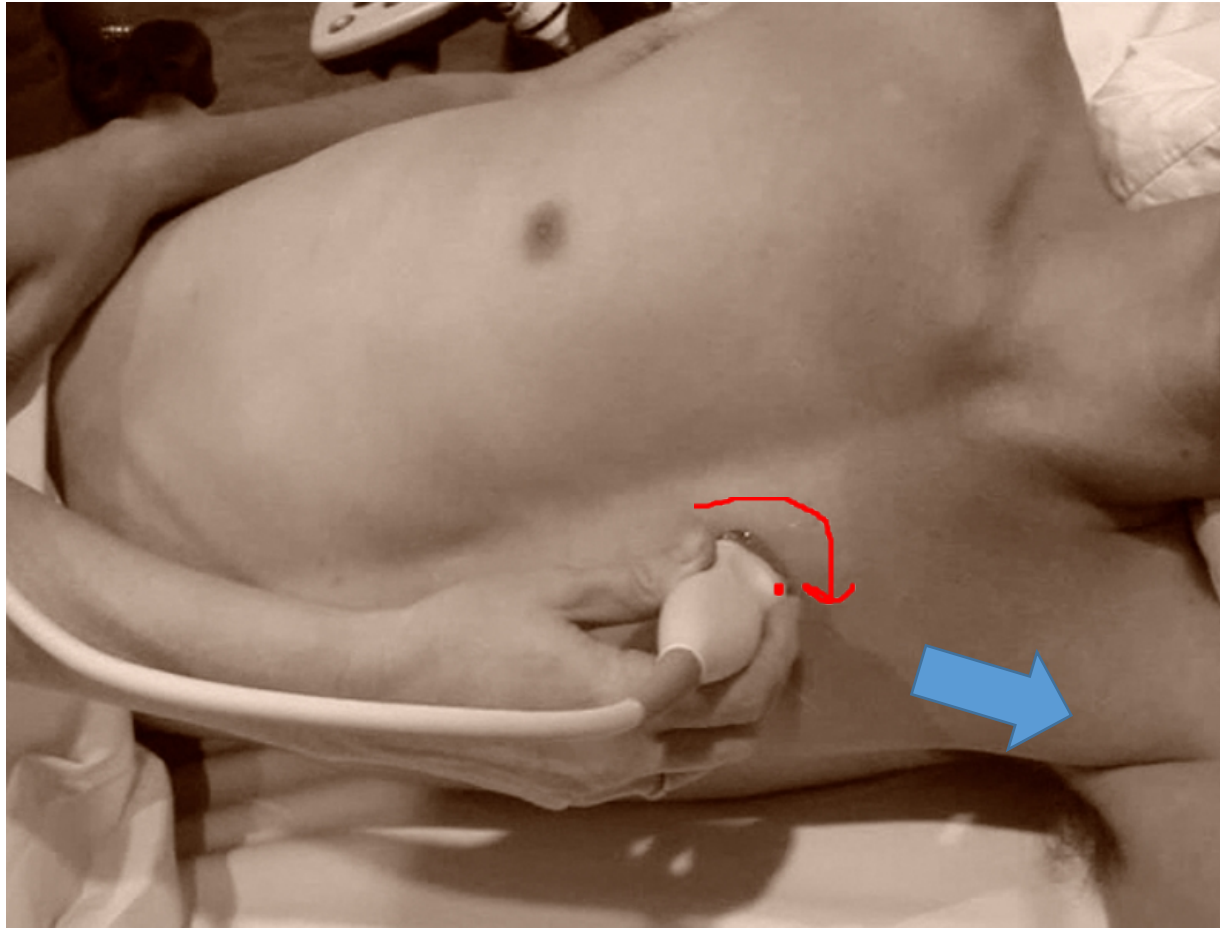

Parasternal Short Views



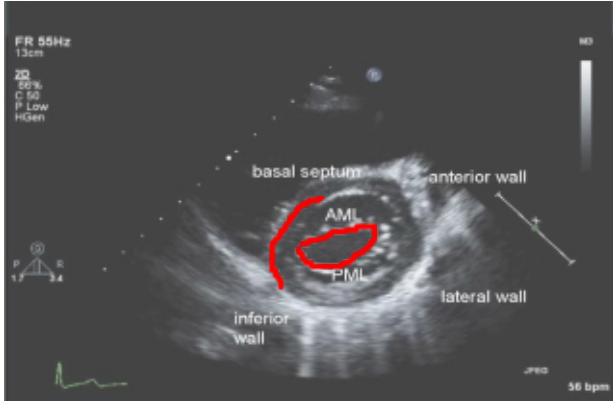

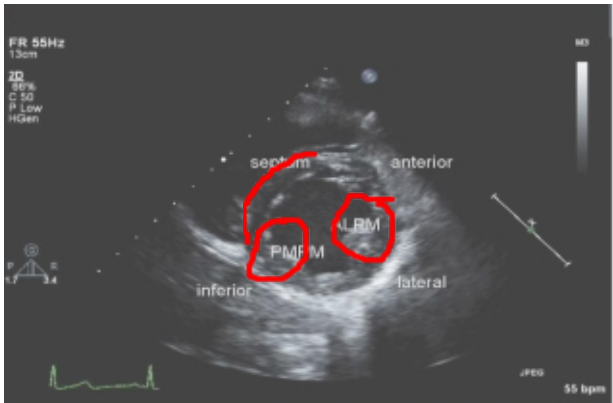

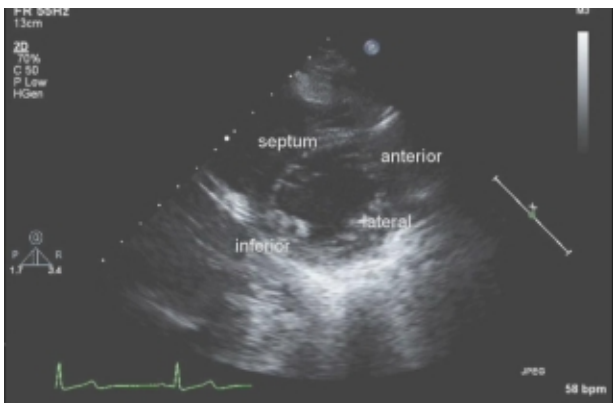

B. Mitral Valve Level



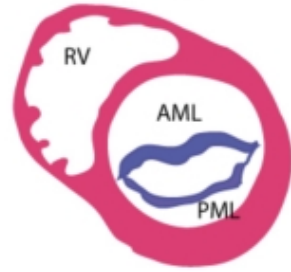

C. Mid-Ventricular Level



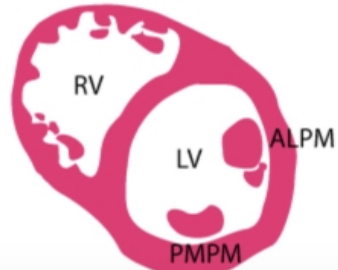

D. Apical Level



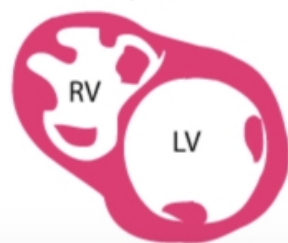

Parasternal Short Axis Views



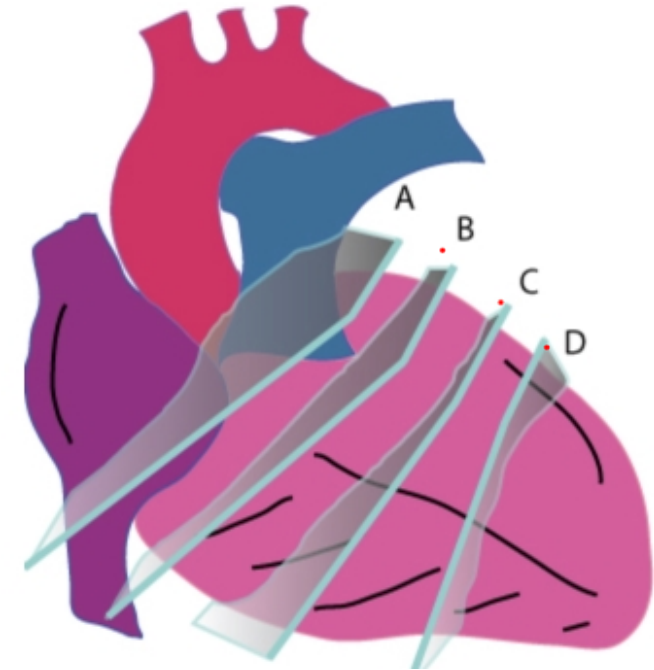

Parasternal Short Axis View

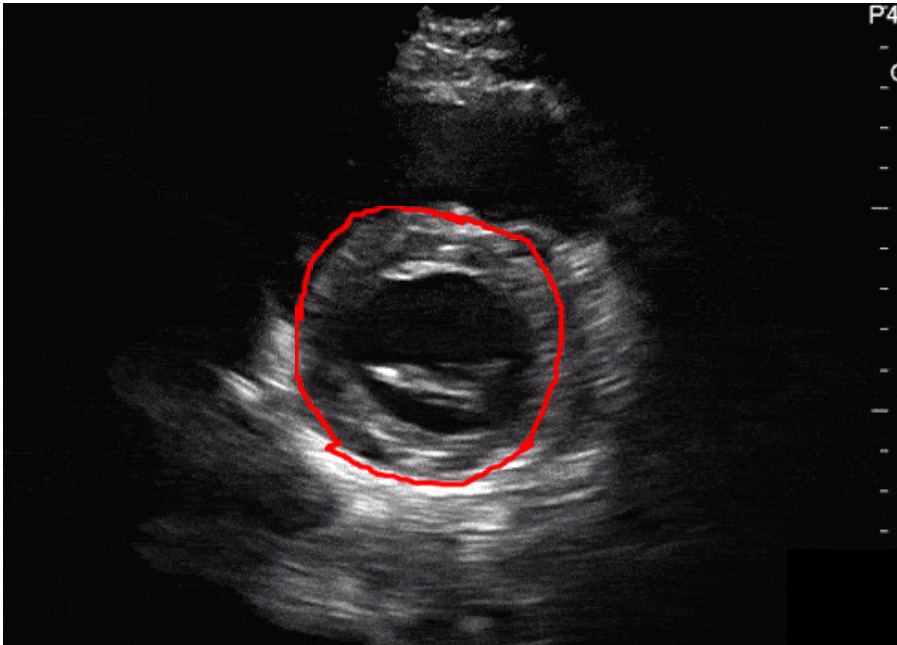

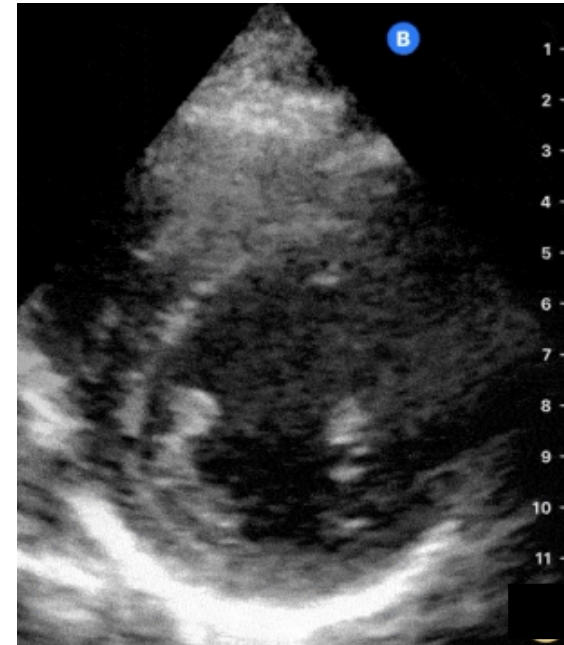

Parasternal Short: Interpretation

- Utility:
 - Gross LV systolic function (at the level of the papillary muscles)
 - RV Size
 - Evaluate for septal flattening or “D Sign”



Apical 4 Chamber View: Patient Positioning



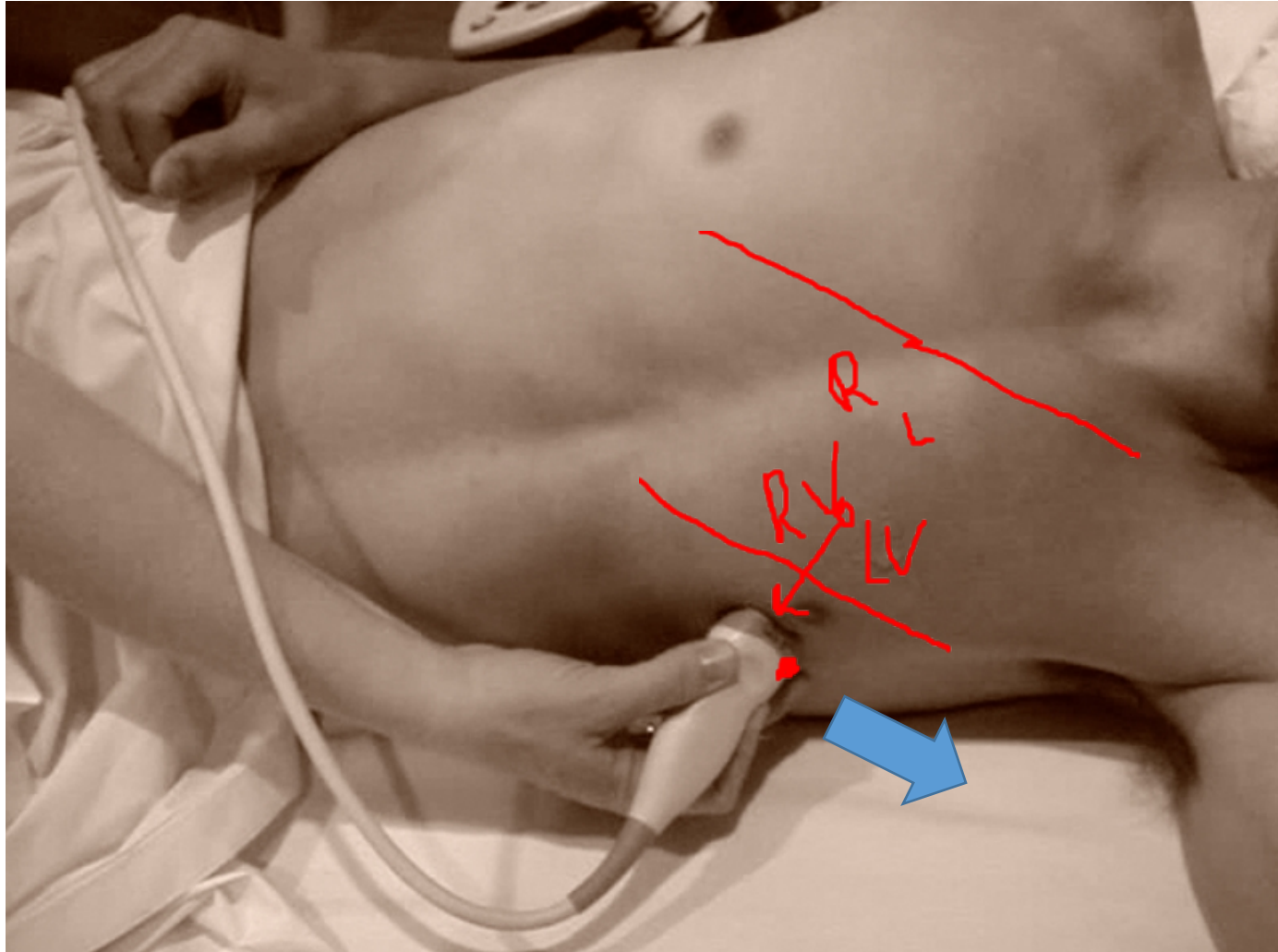

Apical Four Chamber View: Views

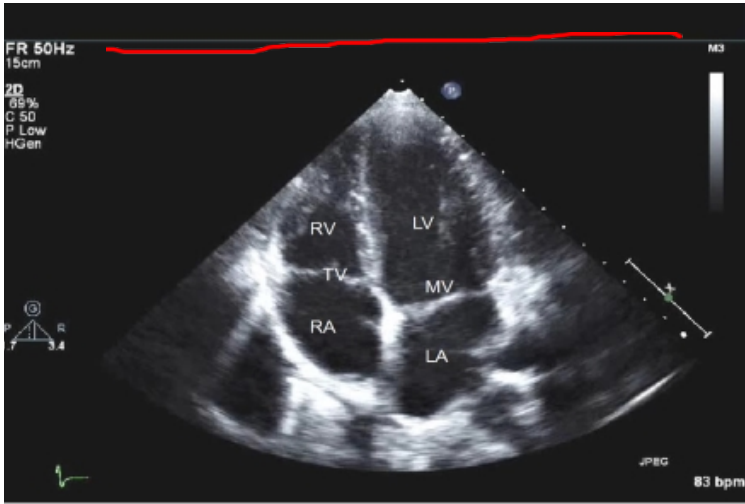

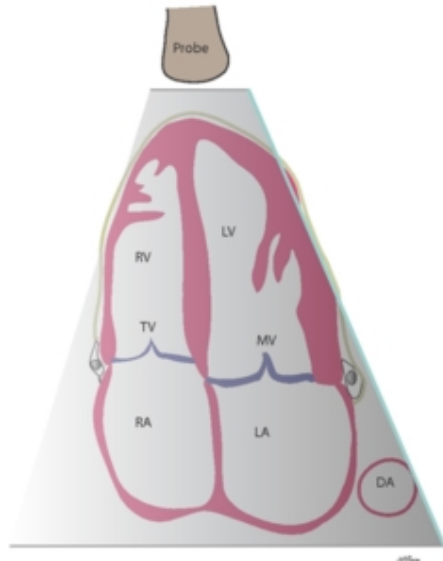

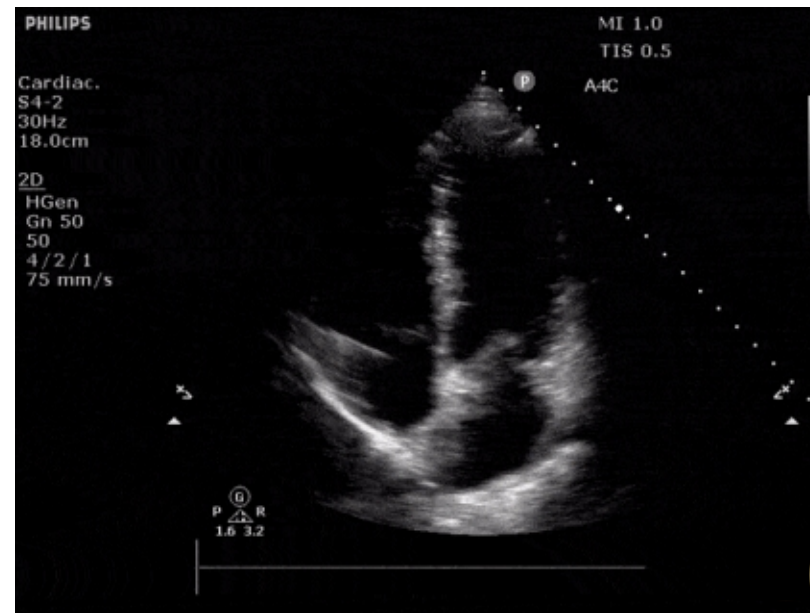

Apical 4: Interpretation

- Utility:
 - LV Systolic function
 - Pericardial Effusion
 - Right Ventricle Size (should be roughly 2/3 size of LV)



Sub-Xiphoid: Patient Positioning



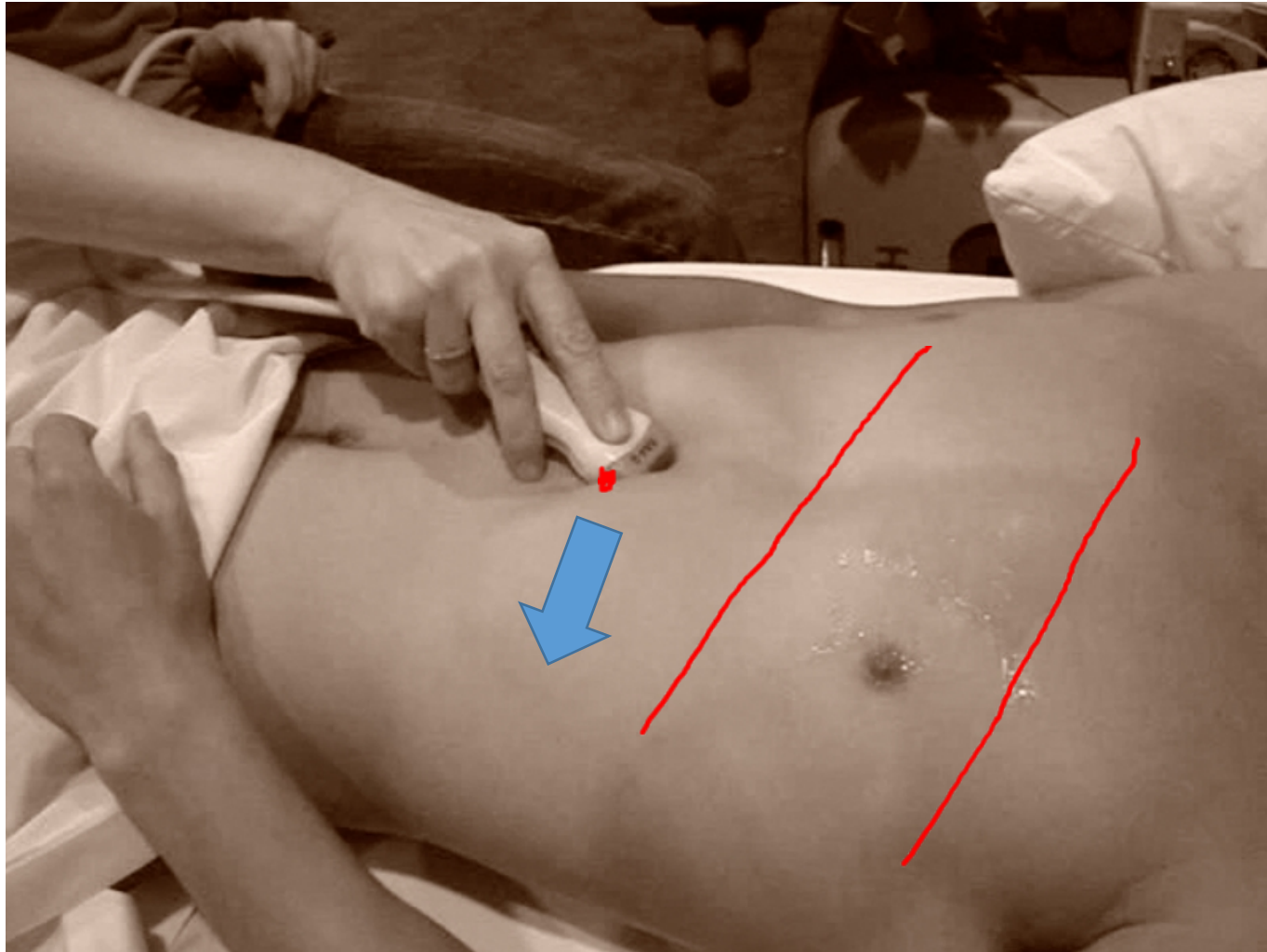

Subcostal/Sub-xiphoid View



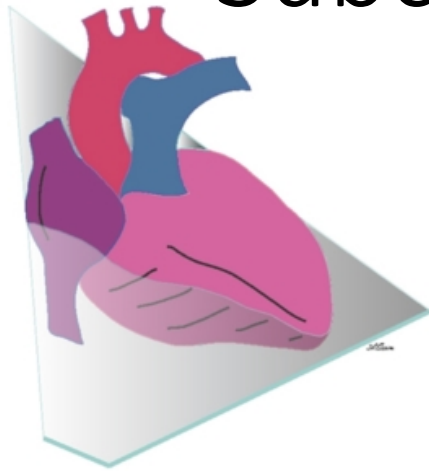

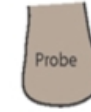

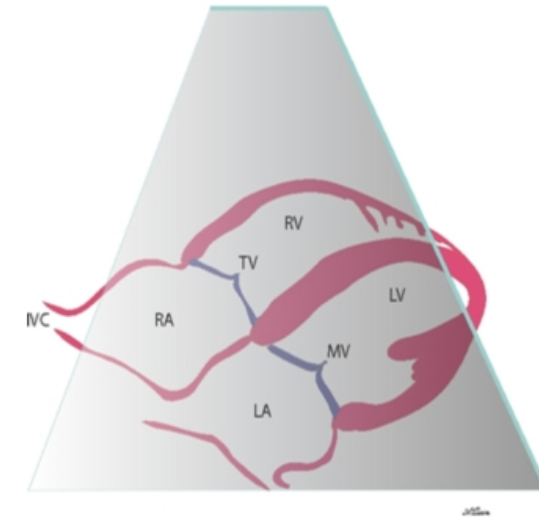

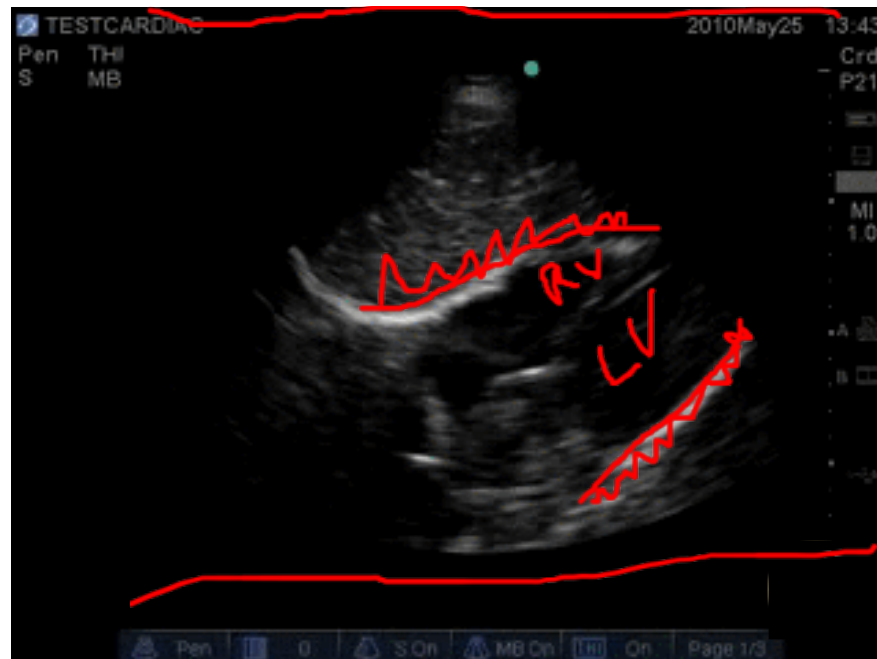

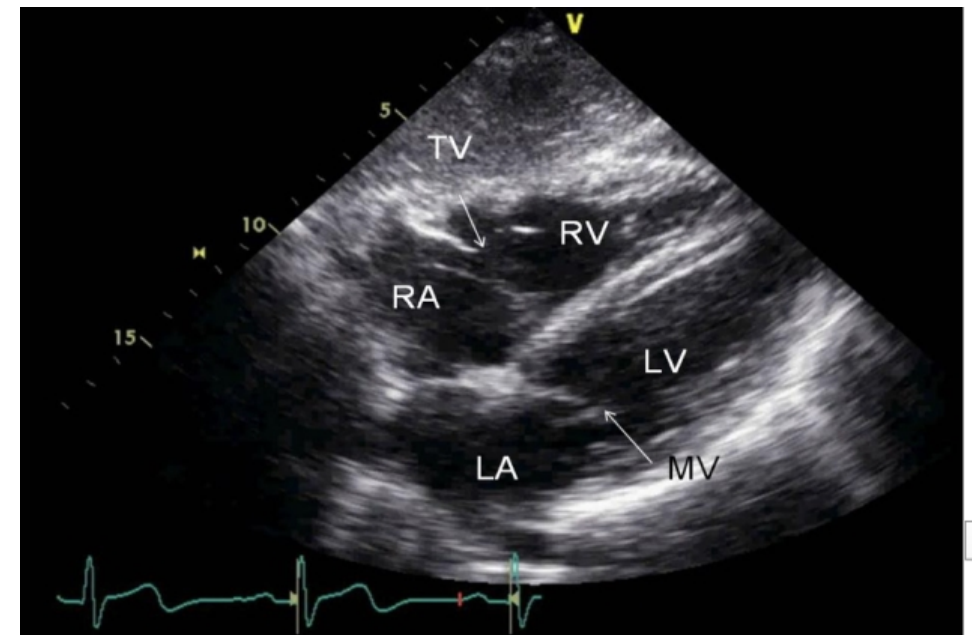

Subcostal View Interpretation

- Utility
 - LV systolic Function
 - Pericardial Effusion
 - Right Ventricular Size



Assessment of LV Function

- Best in Parasternal Long Axis View
 - Visual estimation
 - LV Chamber size not decreasing by $\sim 1/3$, myocardium not thickening during systole, how far anterior leaflet of mitral valve is from septum during diastole (EPSS)
 - EPSS (end point septal separation): distance of anterior leaflet of mitral valve from septum during diastole (should be < 1 cm)

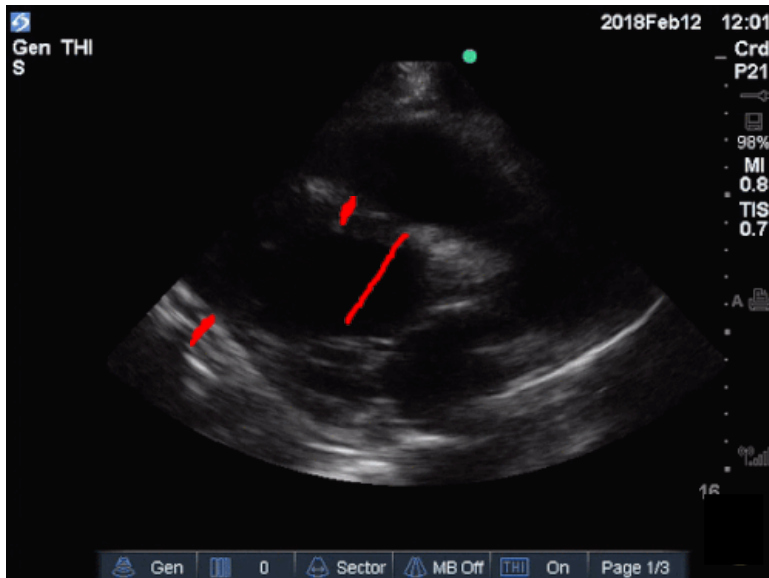

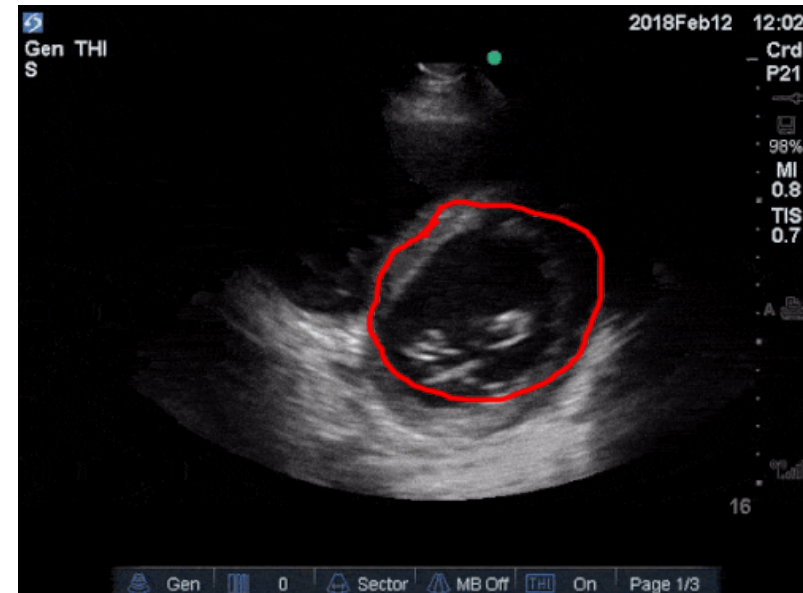

Assessment of RV function

- Best evaluated in apical and short axis view
- In apical view, RV should be $\sim 2/3$ size of LV
- In short axis view, right ventricle may appear dilated secondary to increased pulmonary artery pressures leading to bowing of the inter-ventricular septum into LV, resulting in “D Sign”
- Note: these findings can be seen in acute and chronic RV dysfunction
- Images of D Sign and Enlarged RV



RV Dysfunction



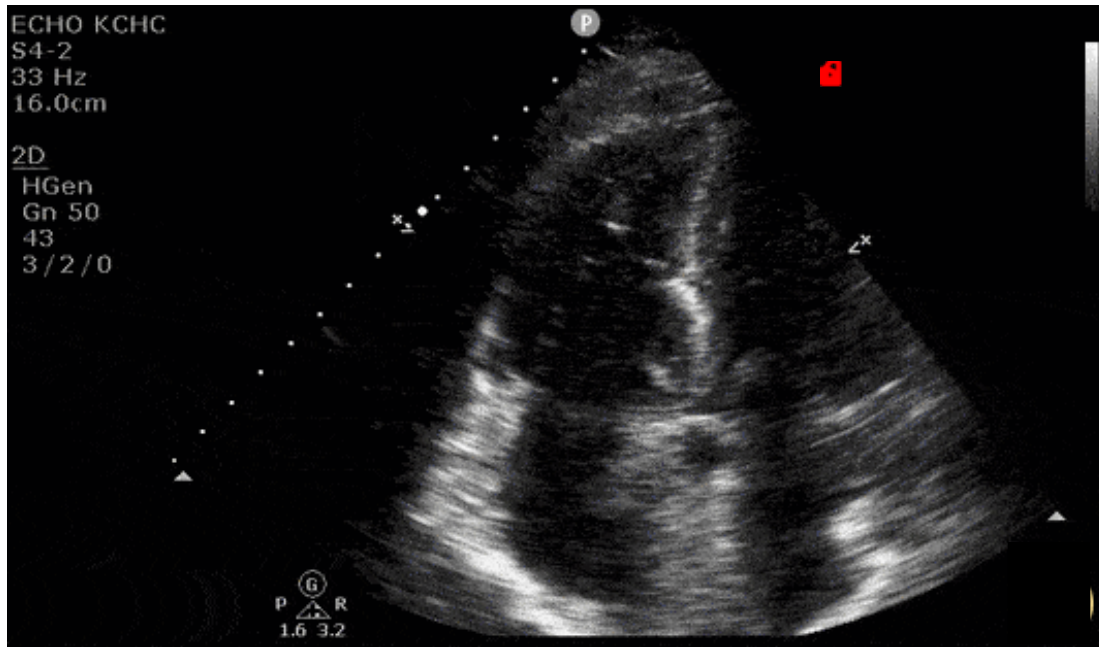

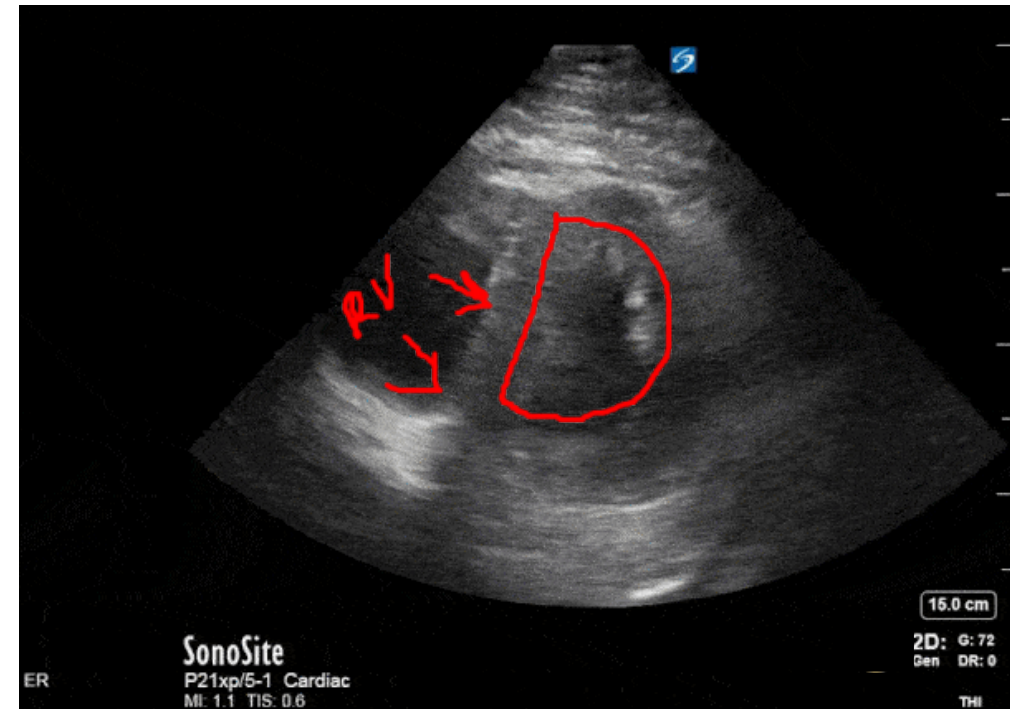

Pericardial Effusion/ Tamponade

- Circumferential pericardial effusion raises suspicion
- Look for Right ventricular Diastolic Collapse, plethoric IVC (decreased venous return to right atrium secondary to high pericardial pressure)
- Possible to view in all 4 views

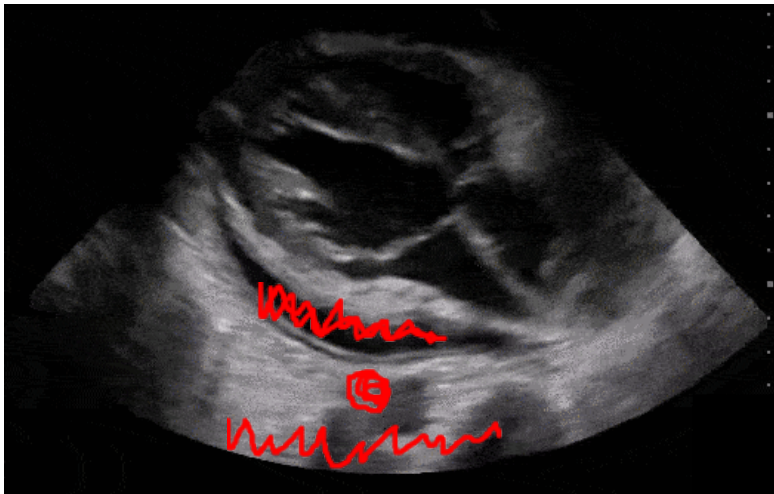

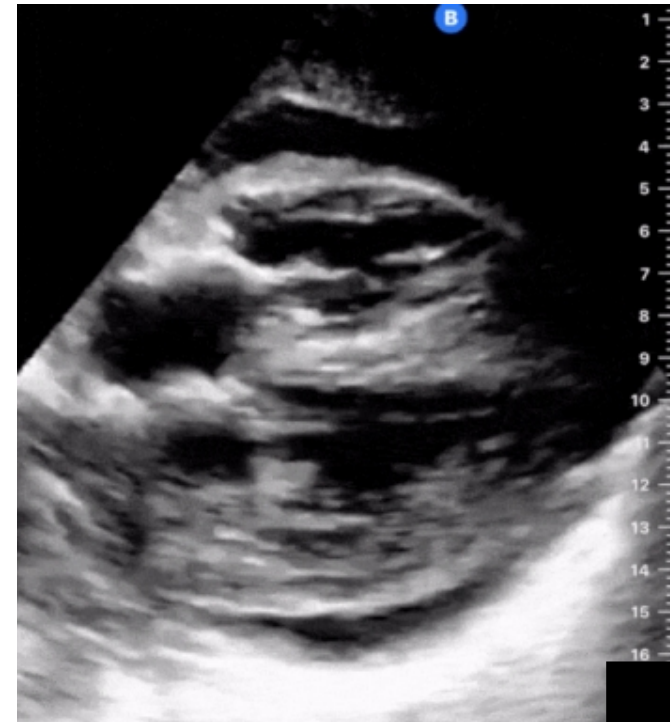

Evaluation of Inferior Vena Cava

- Purpose: Assist in determining volume status of patient
- IVC size and respirophasic variation can be used to estimate right atrial pressure



Patient Positioning: IVC





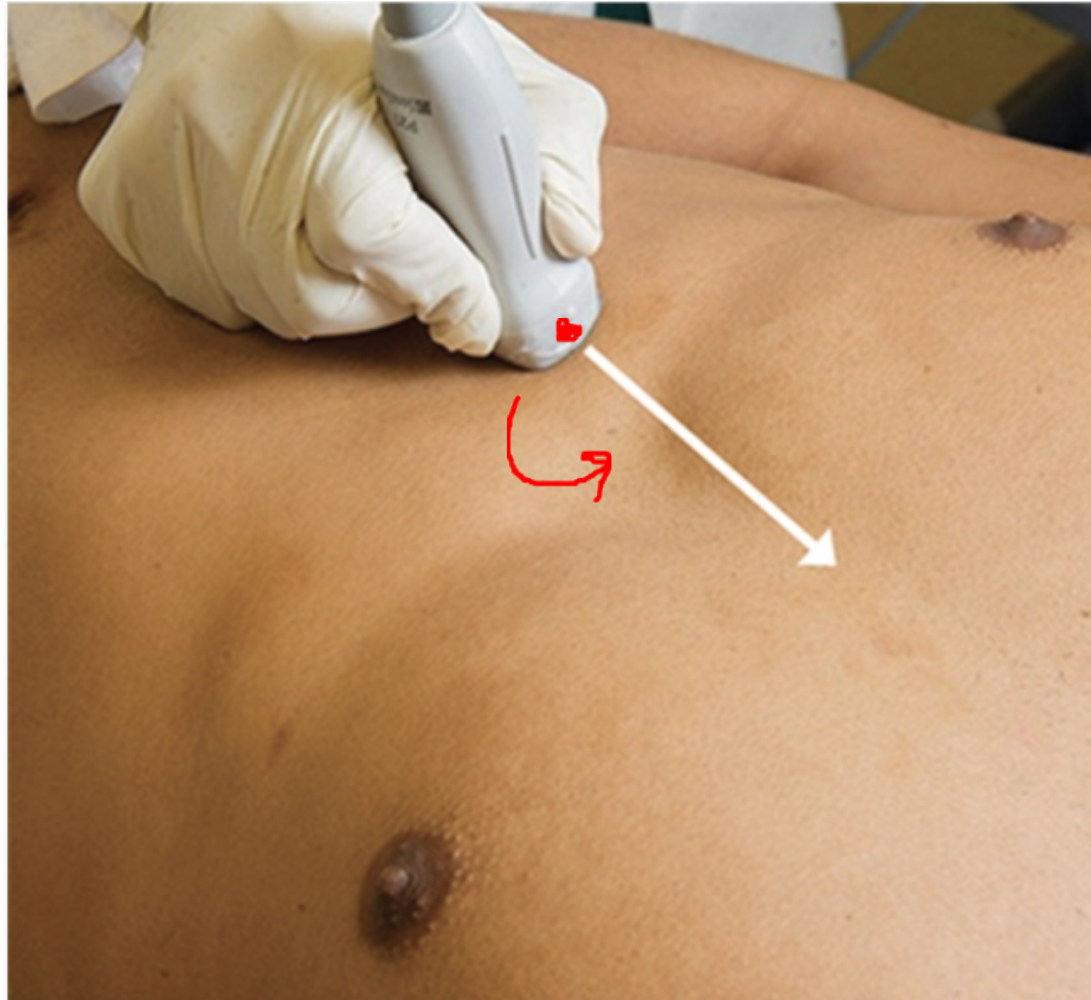

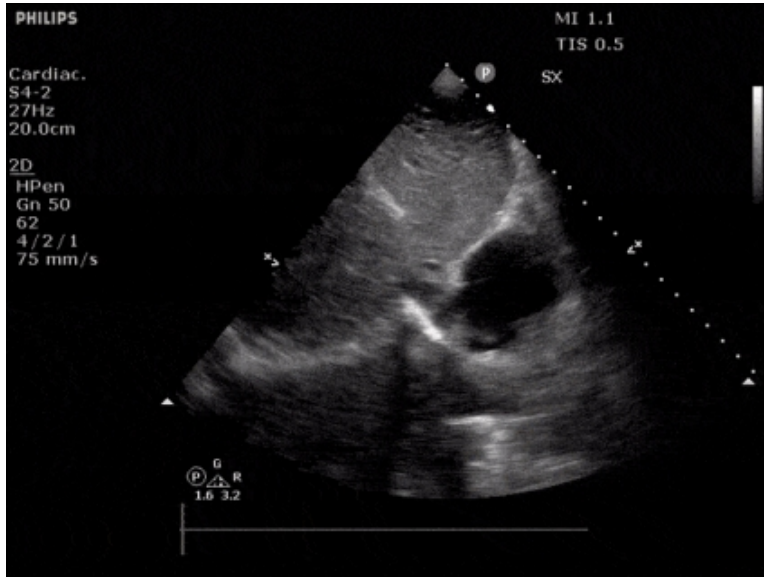

Normal

Max diameter is 1.5 – 2cm, collapses with respiratory variation



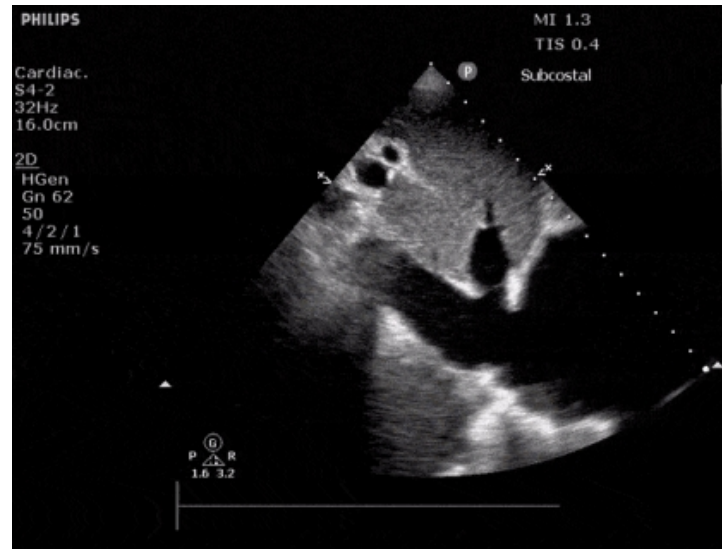

Plethoric

> 2 cm, minimal respiratory variation (LV failure, PE, tamponade, volume overload)



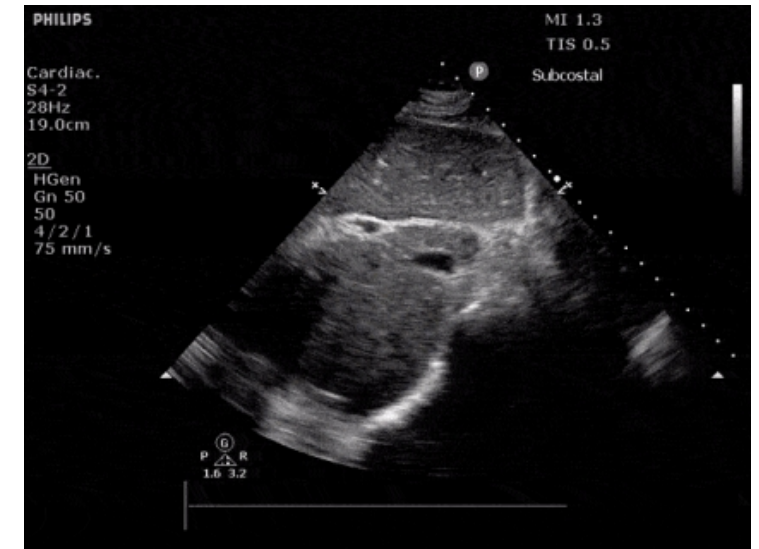

Collapsed

Dehydration
Hypovolemic Shock,
Hemorrhagic Shock



Important: Don't Mistake IVC for Aorta!

IVC ← | → A



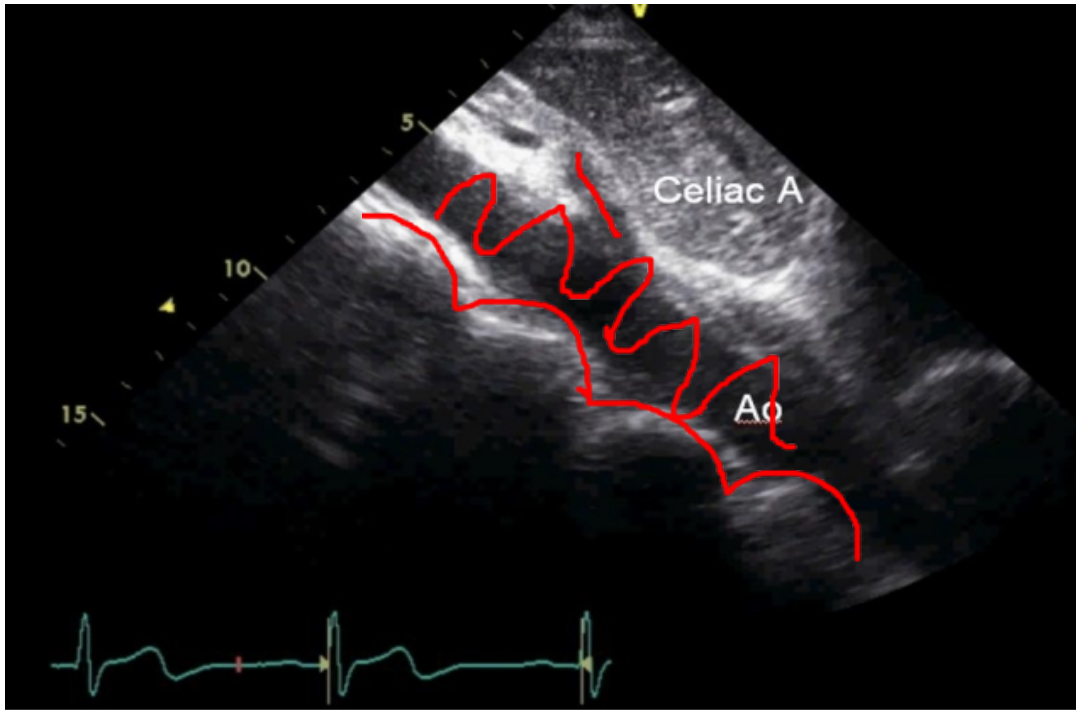

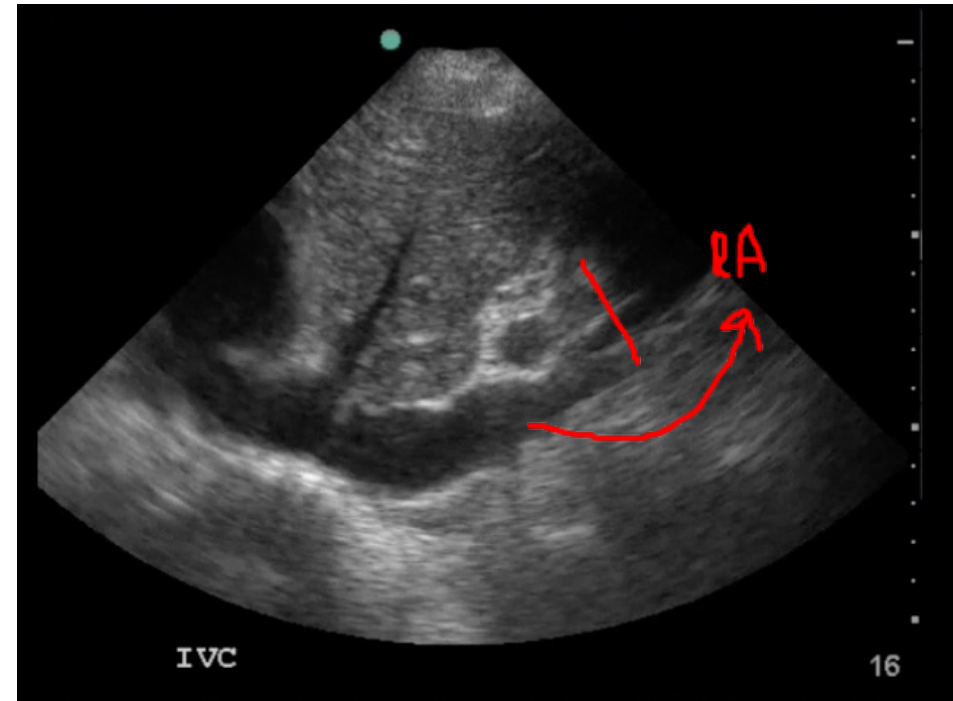

In Summary: Cardiac Pocus

- Answer specific clinical questions
 - Gross Left Ventricular Function, Evaluate for Pericardial Effusion/Tamponade, Right Ventricular Function, Volume Status
- Individual views in the context of all other Views
- Can assist in making real-time clinical decisions
- Obtain Follow up imaging to confirm abnormal findings

